

3D Macula Report

3D OCT-1(Ver.8.20)

Print Date : 2/5/2017



ID : 17-1560

Ethnicity : Asian

Technician :

Name: B.LINGAPPA

Gender : Male

Fixation : OD(R) Macula

DOB : 5/9/1944

Age : 72 Scan : 3D(6.0 x 6.0mm - 512 x 128)

OD(R)

Image Quality : **12** mode : Fine(2.0.0)
Capture Date : 2/5/2017

Retinal thickness map ILM - RPE / Red-free



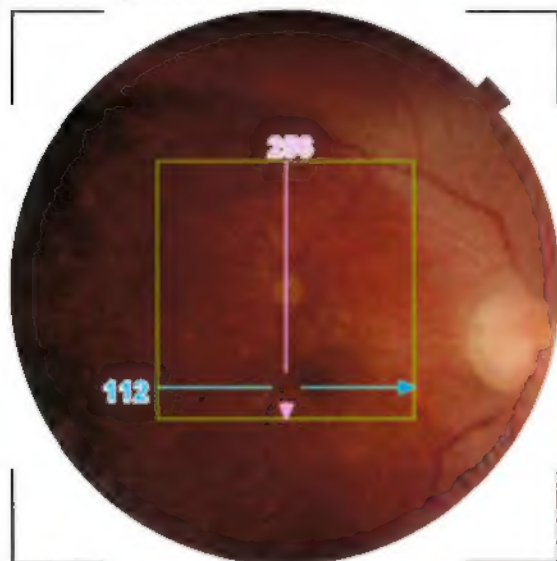

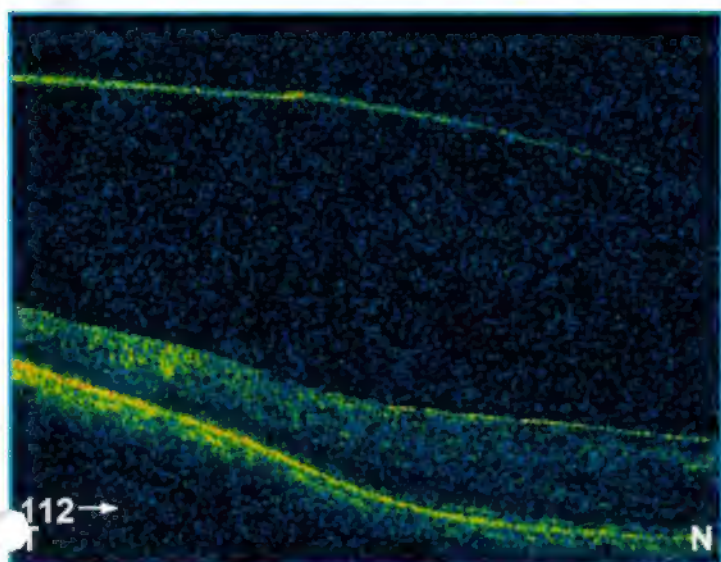

Retinal thickness ILM - RPE(μm)

ETDRS

Shadowgram



	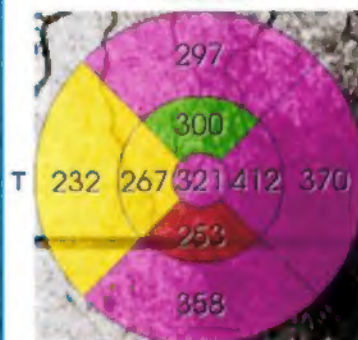  1	5	95	99 (%)	
Average Thickness					(μm) 312.9
Center Thickness					(μm) 314
Total Volume					(mm ³) 8.84



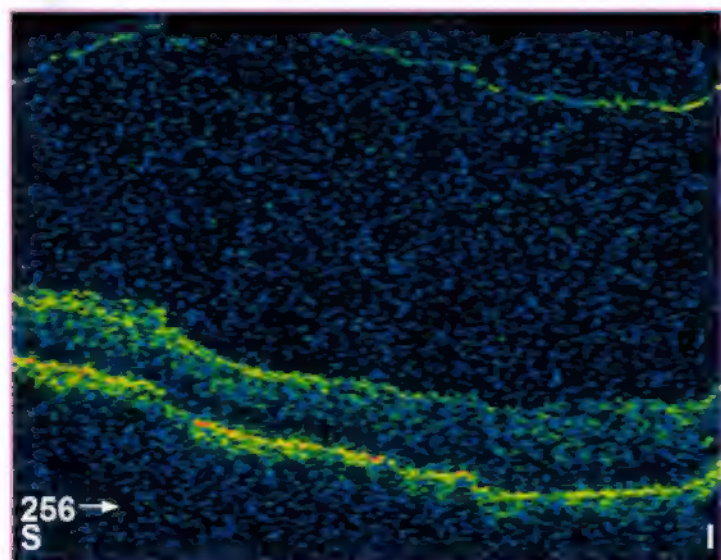

ILM - RPE Map



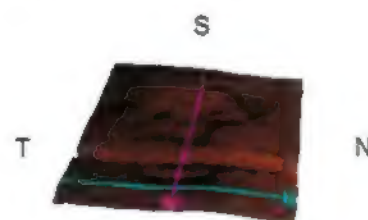

RPE Surface



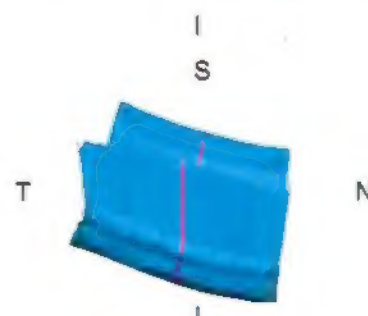

Comments :

Signature :

Date :

PVD
ERM+
PR absent (foveal contour lost), RPE ok.